ANTICANCER RESEARCH

International Journal of Cancer Research and Treatment

ISSN: 0250-7005

Esophageal Stenosis: A Differential Diagnosis Between Esophageal Cancer and Metastasis from Other Neoplasia

IDA PARIS¹, ARSELA PRELAJ¹, CONCETTA ELISA ONESTI¹, ALESSANDRA BALDONI¹, MARIA ROSARIA GIOVAGNOLI², MARIA BASSANELLI¹, SALVATORE LAURO¹ and PAOLO MARCHETTI¹

¹Department of Medical Oncology, S. Andrea Hospital, Rome, Italy; ²Units of Citopatology, S. Andrea Hospital, Rome, Italy

> Reprinted from ANTICANCER RESEARCH 34: 363-366 (2014)

ANTICANCER RESEARCH

International Journal of Cancer Research and Treatment

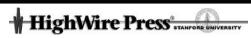

ISSN (print): 0250-7005 ISSN (online): 1791-7530

Editorial Board

P.A. ABRAHAMSSON, Malmö, Sweden B. B. AGGARWAL. Houston, TX, USA T. AKIMOTO, Kashiwa, Chiba, Japan A. ARGIRIS, San Antonio, TX, USA J. P. ARMAND, Toulouse, France V. I. AVRAMIS, Los Angeles, CA, USA R. C. BAST, Houston, TX, USA G. BAUER, Freiburg, Germany E. E. BAULIEU, Le Kremlin-Bicetre, France Y. BECKER, Jerusalem, Israel E. J. BENZ, Jr., Boston, MA, USA J. BERGH, Stockholm, Sweden D. D. BIGNER, Durham, NC, USA A. BÖCKING, Düsseldorf, Germany G. BONADONNA, Milan, Italy F. T. BOSMAN, Lausanne, Switzerland G. BROICH, Monza, Italy J. M. BROWN, Stanford, CA, USA Ø. S. BRULAND, Oslo, Norway M. M. BURGER, Basel, Switzerland M. CARBONE, Honolulu, HI, USA C. CARLBERG, Kuopio, Finland J. CARLSSON, Uppsala, Sweden A. F. CHAMBERS, London, ON, Canada P. CHANDRA, Frankfurt am Main, Germany L. CHENG, Indianapolis, IN, USA J.-G. CHUNG, Taichung, Taiwan, ROC E. DE CLERCQ, Leuven, Belgium W. DE LOECKER, Leuven, Belgium W. DEN OTTER, Amsterdam, The Netherlands E. P. DIAMANDIS, Toronto, ON, Canada G. TH. DIAMANDOPOULOS, Boston, MA, USA D. W. FELSHER, Stanford, CA, USA J. A. FERNANDEZ-POL, Chesterfield, MO, USA I. J. FIDLER, Houston, TX, USA A. P. FIELDS, Jacksonville, FL, USA B. FUCHS, Zurich, Switzerland G. GABBIANI, Geneva, Switzerland R. GANAPATHI, Charlotte, NC, USA A. F. GAZDAR, Dallas, TX, USA J. H. GESCHWIND, Baltimore, MD, USA A. GIORDANO, Philadelphia, PA, USA

R. M. HOFFMAN, San Diego, CA, USA K.-S. JEONG, Daegu, South Korea S. C. JHANWAR, New York, NY, USA J. V. JOHANNESSEN, Oslo, Norway

R. H. GOLDFARB, Saranac Lake, NY, USA

S. HAMMARSTRÖM, Umeå, Sweden

I. HELLSTRÖM, Seattle, WA, USA

L. HELSON, Quakertown, PA, USA

G. GITSCH, Freiburg, Germany

B. KAINA, Mainz, Germany P. -L. KELLOKUMPU-LEHTINEN, Tampere,

B. K. KEPPLER, Vienna, Austria D. G. KIEBACK, Riesa (Dresden), Germany

R. KLAPDOR, Hamburg, Germany U. R. KLEEBERG, Hamburg, Germany

P. KLEIHUES, Zürich, Switzerland E. KLEIN, Stockholm, Sweden

S. D. KOTTARIDIS, Athens, Greece

G. R. F. KRUEGER, Köln, Germany D. W. KUFE. Boston, MA, USA Pat M. KUMAR, Manchester, UK Shant KUMAR, Manchester, UK M. KUROKI. Fukuoka. Japan O. D. LAERUM, Bergen, Norway F. J. LEJEUNE, Lausanne, Switzerland L. F. LIU, Piscataway, NJ, USA D. M. LOPEZ, Miami, FL, USA E. LUNDGREN, Umeå, Sweden H. T. LYNCH, Omaha, NE, USA Y. MAEHARA, Fukuoka, Japan J. MAHER, London, UK J. MARESCAUX, Strasbourg, France J. MARK, Skövde, Sweden S. MITRA. Houston, TX, USA M. MUELLER, Heidelberg, Germany F. M. MUGGIA, New York, NY, USA M. J. MURPHY, Jr., Dayton, OH, USA M. NAMIKI, Kanazawa, Ishikawa, Japan R. NARAYANAN, Boca Raton, FL, USA K. NILSSON, Uppsala, Sweden S. PATHAK, Houston, TX, USA J.L. PERSSON, Malmö, Sweden S. PESTKA, Piscataway, NJ, USA G. J. PILKINGTON, Portsmouth, UK C. D. PLATSOUCAS, Norfolk, VA, USA F. PODO, Rome, Italy A. POLLIACK, Jerusalem, Israel G. REBEL, Strasbourg, France M. RIGAUD, Limoges, France U. RINGBORG, Stockholm, Sweden

A. SETH, Toronto, ON, Canada G. V. SHERBET, Newcastle-upon-Tyne, UK

A. SCHAUER, Göttingen, Germany

M. SCHNEIDER, Wuppertal, Germany

M. ROSELLI, Rome, Italy

G.-I. SOMA, Tokushima, Japan

G. S. STEIN, Burlington, VT, USA T. STIGBRAND, Umeå, Sweden

T. M. THEOPHANIDES, Athens, Greece

B. TOTH, Omaha, NE, USA

P. M. UELAND, Bergen, Norway H. VAN VLIERBERGHE, Ghent, Belgium

P. T. VIHKO, Oulu, Finland

R. G. VILE, Rochester, MN, USA

M. WELLER, Zurich, Switzerland B. WESTERMARK, Uppsala, Sweden

Y. YEN, Duarte, CA, USA M.R.I. YOUNG, Charleston, SC, USA B. ZUMOFF, New York, NY, USA

J. G. DELINASIOS, Athens, Greece Managing Editor

G. J. DELINASIOS, Athens, Greece Assisrtant Managing Editor and Executive Publisher

E. ILIADIS, Athens, Greece Production Editor

Editorial Office: International Institute of Anticancer Research, 1st km Kapandritiou-Kalamou Rd., Kapandriti, P.O. Box 22, Attiki 19014, Greece. Tel / Fax: +30-22950-53389.

E-mails: Editorial Office: journals@iiar-anticancer.org Managing Editor: editor@iiar-anticancer.org

ANTICANCER RESEARCH supports: (a) the establishment and the activities of the INTERNATIONAL INSTITUTE OF ANTICANCER RESEARCH (IIAR; Kapandriti, Attiki, Greece); and (b) the organization of the International Conferences of Anticancer Research.

For more information about ANTICANCER RESEARCH, IIAR and the Conferences, please visit the IIAR website: www.iiar-anticancer.org

Publication Data: ANTICANCER RESEARCH (AR) is published monthly from January 2009. Each annual volume comprises 12 issues. Annual Author and Subject Indices are included in the last issue of each volume. ANTICANCER RESEARCH Vol. 24 (2004) and onwards appears online with Stanford University HighWire Press from April 2009.

Copyright: On publication of a manuscript in AR, which is a copyrighted publication, the legal ownership of all published parts of the paper passes from the Author(s) to the Journal.

Annual Subscription Rates 2014 per volume: Institutional subscription Euro 1,650.00 - print or online. Personal subscription Euro 780.00 - print or online. Prices include rapid delivery and insurance. The complete previous volumes of Anticancer Research (Vol. 1-33, 1981-2013) are available at 50% discount on the above rates.

Subscription Orders: Orders can be placed at agencies, bookstores, or directly with the Publisher. Cheques should be made payable to J.G. Delinasios, Executive Publisher of Anticancer Research, Athens, Greece, and should be sent to the Editorial Office.

Advertising: All correspondence and rate requests should be addressed to the Editorial Office.

Book Reviews: Recently published books and journals should be sent to the Editorial Office. Reviews will be published within 2-4 months.

Articles in ANTICANCER RESEARCH are regularly indexed in all bibliographic services, including Current Contents (Life Sciences), Science Citation Index, Index Medicus, Biological Abstracts, PubMed, Chemical Abstracts, Excerpta Medica, University of Sheffield Biomedical Information Service, Current Clinical Cancer, AIDS Abstracts, Elsevier Bibliographic Database, EMBASE, Compendex, GEOBASE, EMBiology, Elsevier BIOBASE, FLUIDEX, World Textiles, Scopus, Progress in Palliative Care, Cambridge Scientific Abstracts, Cancergram (International Cancer Research Data Bank), MEDLINE, Reference Update - RIS Inc., PASCAL-CNRS, Inpharma-Reactions (Datastar, BRS), CABS, Immunology Abstracts, Telegen Abstracts, Genetics Abstracts, Nutrition Research Newsletter, Dairy Science Abstracts, Current Titles in Dentistry, Inpharma Weekly, BioBase, MedBase, CAB Abstracts/Global Health Databases, Investigational Drugs Database, VINITI Abstracts Journal, Leeds Medical Information, PubsHub, Sociedad Iberoamericana de Información Científica (SIIC) Data Bases.

Authorization to photocopy items for internal or personal use, or the internal or personal clients, is granted by ANTICANCER RESEARCH, provided that the base fee of \$2.00 per copy, plus 0.40 per page is paid directly to the Copyright Clearance Center, 27 Congress Street, Salem, MA 01970, USA. For those organizations that have been granted a photocopy license by CCC, a separate system of payment has been arranged. The fee code for users of the Transactional Reporting Service is 0250-7005/2014 \$2.00 +0.40.

The Editors and Publishers of ANTICANCER RESEARCH accept no responsibility for the opinions expressed by the contributors or for the content of advertisements appearing therein.

Copyright© 2014, International Institute of Anticancer Research (Dr. John G. Delinasios), All rights reserved. D.T.P. BY IIAR PRINTED BY ENTYPO, ATHENS, GREECE PRINTED ON ACID-FREE PAPER

Esophageal Stenosis: A Differential Diagnosis Between Esophageal Cancer and Metastasis from Other Neoplasia

IDA PARIS¹, ARSELA PRELAJ¹, CONCETTA ELISA ONESTI¹, ALESSANDRA BALDONI¹, MARIA ROSARIA GIOVAGNOLI², MARIA BASSANELLI¹, SALVATORE LAURO¹ and PAOLO MARCHETTI¹

¹Department of Medical Oncology, S. Andrea Hospital, Rome, Italy; ²Units of Citopatology, S. Andrea Hospital, Rome, Italy

Abstract. Background: The occurrence of radiological mediastinal lymphadenopathy as the only evidence of tumor recurrence of cervical carcinoma is very rare. We report on such a case with stenosis of the esophagus. Case Report: A 36-yearold Caucasian woman, without any relevant history of gynecological cancer, underwent a trans-vaginal ultrasound with evidence of any cervical lesion locally extended. After histologically-proven diagnosis of squamous cell carcinoma of the cervix uterine, the patient was treated by neoadjuvant chemoradiation, followed by total abdominal hysterectomy with bilateral salpingoophorectomy. A subsequent close follow-up was negative for recurrence of disease until December 2008, two years after diagnosis. At that period, the patient experienced cough and severe dysphagia and for this reason she underwent several examinations including esophagogastroduodenoscopy, whole-body computed tomographic scan and bronchoscopy with transbronchial needle aspiration. Histology led to diagnosis of recurrence of cervical cancer, HPV31-positive, in multiple mediastinal lymphnodes, with infiltration of the esophageal mucosa. Conclusion: Mediastinal lymphade-nopathy in patients with a history of cervical carcinoma should be suspicious of metastatic disease, even if there is no radiological evidence of distant metastases.

Cervical cancer ranks as the second most common malignancy in women worldwide, with the majority (80% of new cases) appearing in developing countries (1). Approximately 80% of primary cervical carcinomas arise from pre-existing squamous dysplasias (2). Despite aggressive local therapy leading to excellent local control, the incidence of distant metastases in patients with invasive

Correspondence to: Concetta Elisa Onesti, Department of Medical Oncology, Ospedale S. Andrea, via di Grottarossa n°1035-1039, 00189, Rome, Italy. Tel: +39 0633776079, Fax: +39 0633775608, e-mail: elisaonesti@gmail.com

Key Words: Esophageal stenosis, mediastinal lymph node, cervical cancer, recurrence of cervical carcinoma.

carcinoma of the uterine cervix is high (3). Approximately 70% of recurrences from cervical cancer are estimated to be distant or a combination of local and distant metastases (4). The incidence of metastases to other organs is 56%. The most frequent sites are the lung, abdominal cavity, liver, and gastrointestinal tract (3). Thoracic metastatic localization by cervical cancer includes lung parenchyma, pleura, bronchial tree, lymph nodes, lymphatics and chest wall (5). The incidence of clinically-apparent lymph node involvement is 22%, mainly to para-aortic, supraclavicular, and inguinal nodes (3). Few cases of isolated mediastinal lymph node metastases from cervical cancer have been reported in the literature (6-9), with no previous case describing an extensive infiltration of the esophagus by mediastinal lymph node metastases from cervical cancer recurrence. Distant metastases are detected in clinically-advanced stages with symptoms such as cough, hemoptysis, dysphagia and pain (10), mimicking other neoplastic disease.

Case Report

A 36-year-old Caucasian woman, without any personal clinical history of cancer, underwent a trans-vaginal ultrasound in May 2007 which showed cervix echotexture subverted by the presence of a polycyclic formation of 58×28×54 mm extending to the left side. To confirm the lesion, the patient underwent a pelvic magnetic resonance imaging (MRI) scan that documented an expansive lesion of the uterine cervix of 5×4 cm, with spiculated and polycyclic margins infiltrating the adipose tissue of both parametria. Below, the lesion extended into the vagina with involvement of the left fornix and, marginally, also of the right fornix. Abdominal computed tomography (CT) scan confirmed the expansive hypodense cervical lesion with a peripheral ring of contrast enhancement and cervical margins preserved; it also showed that the lesion displaced, without signs of infiltration, the fundus bladder and the right juxta-vesical urether. Endo-cervical biopsies of the lesion documented squamous cell carcinoma with stromal invasion. From June to July 2007 a neoadjuvant chemo-radiotherapy was

0250-7005/2014 \$2.00+.40

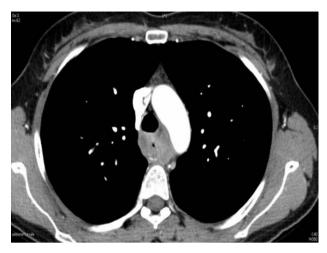

Figure 1. Chest scan: stenotic esophagus.

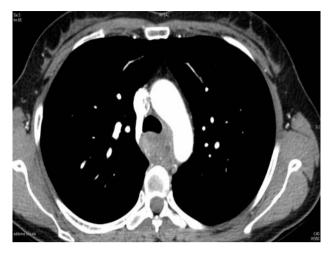

Figure 2. Chest scan: mediastinal lymph node metastasis.

performed. Multimodal treatment was performed with intravenous cisplatin in continuous infusion. In August 2007, the patient was evaluated by a pelvic MRI that showed a size reduction of the lesion (25 mm vs. 50×40 mm) but the extension in adipose tissue was more evident in the left parametrium with vagina infiltration. Hysterectomy according to Piver III was performed with bilateral salpingectomy and bilateral pelvic lymphadenectomy. Histological examination documented the absence of residual tumor in both the left and right parametria, in fallopian tube and in all 15 lymph nodes removed, with free vaginal resection margins. Subsequent follow-up was negative until December 2008 (15 months from diagnosis), until the appearance of epigastric pain, orthodox dysphagia, cough, vomiting and weight loss of 8 kg in three weeks. Esophagogastroduodenoscopy showed gastroesophageal reflux disease that was treated with esomeprazole and domperidone without any clinical benefit. For this reason, in February 2009, the patient came to the emergency room of hospital and was submitted to further esophagogastroduodenoscopy that showed stenosis at 34 cm from the dental arch. Staging with whole-body CT with contrast scan confirmed the presence of the hypodense esophageal tissue, with heterogeneous contrast enhancement in the middle third and lower third of the esophagus, for a cranio-caudal extension of about 10 cm. Critical stenosis determined dilatation of the first third of esophagus and loss of periesophageal planes of cleavage. Cleavage with the ascending aorta was preserved (Figure 1). CT scan showed subcentimetric lymph nodes in the right paratracheal and precarinal side, and lomboaortic lymph nodes of about 20 mm (Figure 2). The patient underwent fibrobroncoscopy with transbronchial needle aspiration (TBNA) into retro-

carenal lymph node then cytological examination documented neoplastic cells from cervix uterine neoplasm positive for Human Papilloma Virus-31 (HPV31) (Figures 3-4). Because of clinical worsening in dysphagia and cough, the patient was submitted to Savary dilatation with esophageal stenting. Moreover the patient was subjected to first-line chemotherapy with cisplatin 75 mg/m² on day 1 and vinorelbine 25 mg/m² on day 1 and 8, every 21 days, for two courses with good tolerance to treatment. In April 2009 (one year and eleven months after diagnosis), the patient came to our attention with fever (38.5°C) and persistent productive cough. The CT scan documented alveolar filling areas diffuse and widely confluent with aspects of 'tree in bud' compatible with bronchopulmonary inflammation and the presence of metastatic lymph nodes infiltrating the carina with diameter of 2.5 mm, the paraesophageal area, the right principal bronchus with 2.6 mm diameter. Considering this pneumonia, the patient underwent antibiotic therapy with improvement of the clinical status and CT scan. The third cycle of chemotherapy was infused with a 25% dose reduction for the altered performace status of patient. The patient was evaluated with a whole-body CT scan after the third cycle of chemotherapy. Staging of disease demonstrated reduction of the flogistic areas in the right lower lobe, with progressive disease in lymph nodes (17 mm) at the hepatic hilum. The patient died one year after diagnosis of thoracic recurrence.

Conclusion

The peculiarity of this case is associated with the pattern of recurrence of cervical uterine cancer. Despite regular followup, the patient experienced distant recurrence of disease that

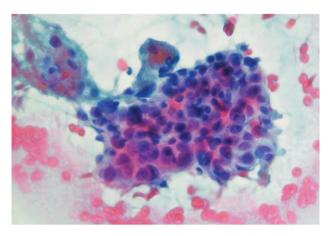

Figure 3. Diff Quick stain (×40): This fast stain is performed during the rapid on site cytology evaluation (ROSE) to assess immediately cytological sample quality and quantity. In this field, neoplastic cells are arranged singularly, showing a marked nuclear pleomorphism with chromatin clumping.

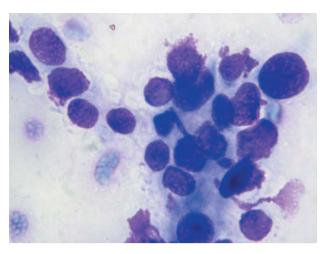

Figure 4. Papanicolaou stain (\times 40): Neoplastic cells are arranged in a syncytial mass in which they have indistinct boundaries. Cells appear highly pleomorphic with marked change of nuclear size and shape.

occurred with an important lesion determining severe symptoms. Most recurrences from cervical cancer are detected within 18 months after diagnosis, and the peak period of detection is, generally, 9-12 months after diagnosis (10). For this reason, it is very important to identify low- and high-risk patients. In patients with early-stage cervical cancer treated with radical surgery, adverse pathological factors, in addition to nodal metastases, include larger tumour size, deep cervical-stromal invasion, lymphovascular space involvement, and extension to the vagina or parametria (11, 12). Large tumours are related to an higher risk of extrapelvic disease, as well as to central recurrence after treatment (13). Therefore, in our opinion, high-risk patients should be accurately investigated with annual positronemission tomography (PET) with 18-F-fluorodeoxyglucose (FDG), a technique that can detect early local or distant recurrence (14-16). The importance of PET-FDG is provided in current NCCN guidelines (2013). Moreover, the gastrointestinal tract is a common site for both primary and metastatic carcinomas and the differential diagnosis can be hard to achieve, particularly when a metastatic tumor involves the mucosal surface (17). Some studies have demonstrated a correlation between the pathogenesis of squamous cell carcinoma of the esophagus, head and neck cancer and HPV infection (18, 19), but in this case, TBNA of the lymph node showed that the cytological architecture in metastasis was similar to the cellular architecture of the primary tumor both positive for HPV31, suggesting a lymphatic metastatic spread with esophageal infiltration. Macroscopic evaluation during esophagogastroduodenoscopy, showed a normal mucosa in the esophagus with ab estrinseco

infiltration. In conclusion, mediastinal lymphadenopathy in patients with a history of cervical carcinoma should be considered suspicious for metastatic disease until proven otherwise, even if there is no radiological evidence of other distant metastases.

Conflicts of Interest

The Authors declare that they have no competing interests.

References

- 1 Parkin DM, Bray F, Ferlay J and Pisani P: Global cancer statistics, 2002. CA Cancer J Clin 55(2): 74-108, 2005.
- 2 Waggoner SE: Cervical cancer. Lancet 361(9376): 2217-2225, 2003.
- 3 Fagundes H, Perez CA, Grigsby PW and Lockett MA: Distant metastases after irradiation alone in carcinoma of the uterine cervix. Int J Radiat Oncol Biol Phys 24(2): 197-204, 1992.
- 4 Disaia PJ and Creasman WT: Clinical Gynecologic Oncology. 6th ed. St. Louis, MO: Mosby: 89-93, 2001.
- 5 Shin MS, Shingleton HM, Partridge EE, Nicolson VM and Ho KJ: Squamous Cell Carcinoma of the Uterine Cervix: Patterns of Thoracic Metastases. Invest Radiol 30(12): 724-729, 1995.
- 6 Onal C, Oymak E, Findikcioglu A and Reyhan Mint J: Isolated Mediastinal Lymph Node False Positivity of [¹⁸F]-Fluorodeoxyglucose-Positron Emission Tomography/Computed Tomography in Patients With Cervica Cancer. Gynecol Cancer 23(2): 337-342, 2013.
- Margulies AL, Peres A, Barranger E, Perreti I, Brouland JF, Toubet E, Sarda-Mantel LE, Thoury A, Chis C, Walker F, Luton D, Delpech Y and Koskas M: Selection of patients with advanced-stage cervical cancer for para-aortic lymphadenectomy in the era of PET/CT. Anticancer Res 33(1): 283-286, 2013.

- 8 Perez-Medina T, Pereira A, Mucientes J, García-Espantaleón M, Jiménez JS, Calles L, Rodríguez B and Iglesias E: Prospective evaluation of 18-fluoro-2-deoxy-D-glucose positron emission tomography for the discrimination of paraaortic nodal spread in patients with locally advanced cervical carcinoma. Int J Gynecol Cancer 23(1): 170-175, 2013.
- 9 Bruno P, Pisani L, Ricci A, Falasca C, Giarnieri E, Mariotta S and Giovagnoli MR: Cytology on transbronchial needle aspiration (TBNA): not only for lung cancer. Anticancer Res 30(11): 4769-4772, 2010.
- 10 Ryu SY, Kim MH, Choi SC, Choi CW and Lee KH: Detection of early recurrence with ¹⁸F-FDG PET in patients with cervical cancer. J Nucl Med 44(3): 347-352, 2003.
- 11 Tsai CS, Lai CH, Wang CC, Chang JT, Chang TC, Tseng CJ and Hong JH: The prognostic factors for patients with early cervical cancer treated by radical hysterectomy and postoperative radiotherapy. Gynecol Oncol 75: 328-333, 1999.
- 12 Delgado G, Bundy B, Zaino R, Sevin BU, Creasman WT and Major F: Prospective surgical-pathological study of disease-free interval in patients with stage IB squamous cell carcinoma of the cervix: A Gynecologic Oncology Group study. Gynecol Oncol 38: 352-357, 1990.
- 13 Perez CA, Grigsby PW, Chao KS, Mutch DG and Lockett MA: Tumor size, irradiation dose, and long-term outcome of carcinoma of uterine cervix. Int J Radiat Oncol Biol Phys 41: 301-317, 1998.
- 14 Netzer I, Sobeh S, Keidar Z, Lowenstein L, Lavie O, Yosef RB and Amit A: To operate or to radiate: the added value of the maximal standardized uptake value in PET-FDG in cervical cancer patients. Med Oncol 30(2): 558, 2013.

- 15 Herrera FG and Prior JO: The role of PET/CT in cervical cancer. Front Oncol *3*: 34, 2013.
- 16 Meads C, Auguste P, Davenport C, Małysiak S, Sundar S, Kowalska M, Zapalska A, Guest P, Thangaratinam S, Martin-Hirsch P, Borowiack E, Barton P, Roberts T and Khan K: Positron emission tomography/computerised tomography imaging in detecting and managing recurrent cervical cancer: systematic review of evidence, elicitation of subjective probabilities and economic modelling. Health Technol Assess 17(12): 1-323, 2013.
- 17 Estrella JS, Wu TT, Rashid A and Abraham SC: Mucosal colonization by metastatic carcinoma in the gastrointestinal tract: a potential mimic of primary neoplasia. Am J Surg Pathol *35*(*4*): 563-572, 2011.
- 18 Paz IB, Cook N, Odom-Maryon T, Xie Y and Wilczynski SP: Human papillomavirus (HPV) in head and neck cancer. An association of HPV 16 with squamous cell carcinoma of Waldeyer's tonsillar ring. Cancer 79(3): 595-604, 1997.
- 19 Zhang D, Zhang Q, Zhou L, Huo L, Zhang Y, Shen Z and Zhu Y: Comparison of prevalence, viral load, physical status and expression of human papillomavirus-16, -18 and -58 in esophageal and cervical cancer: a case-control study. BMC Cancer 26; 10: 650, 2010.

Received November 9, 2013 Revised December 2, 2013 Accepted December 3, 2013

Instructions to Authors 2014

General Policy. ANTICANCER RESEARCH (AR) will accept original high quality works and reviews on all aspects of experimental and clinical cancer research. The Editorial Policy suggests that priority will be given to papers advancing the understanding of cancer causation, and to papers applying the results of basic research to cancer diagnosis, prognosis, and therapy. AR will also accept the following for publication: (a) Abstracts and Proceedings of scientific meetings on cancer, following consideration and approval by the Editorial Board; (b) Announcements of meetings related to cancer research; (c) Short reviews (of approximately 120 words) and announcements of newly received books and journals related to cancer, and (d) Announcements of awards and prizes.

The principal aim of AR is to provide prompt publication (print and online) for original works of high quality, generally within 1-2 months from final acceptance. Manuscripts will be accepted on the understanding that they report original unpublished works on the cancer problem that are not under consideration for publication by another journal, and that they will not be published again in the same form. All authors should sign a submission letter confirming the approval of their article contents. All material submitted to AR will be subject to review, when appropriate, by two members of the Editorial Board and by one suitable outside referee. The Editors reserve the right to improve manuscripts on grammar and style.

The Editors and Publishers of AR accept no responsibility for the contents and opinions expressed by the contributors. Authors should warrantee due diligence in the creation and issuance of their work.

NIH Open Access Policy. The journal acknowledges that authors of NIH funded research retain the right to provide a copy of the final manuscript to the NIH four months after publication in ANTICANCER RESEARCH, for public archiving in PubMed Central.

Copyright. Once a manuscript has been published in ANTICANCER RESEARCH, which is a copyrighted publication, the legal ownership of all published parts of the paper has been transferred from the Author(s) to the journal. Material published in the journal may not be reproduced or published elsewhere without the written consent of the Managing Editor or Publisher.

Format. Two types of papers may be submitted: (i) Full papers containing completed original work, and (ii) review articles concerning fields of recognisable progress. Papers should contain all essential data in order to make the presentation clear. Reasonable economy should be exercised with respect to the number of tables and illustrations used. Papers should be written in clear, concise English. Spelling should follow that given in the "Shorter Oxford English Dictionary".

Manuscripts. Submitted manuscripts should not exceed fourteen (14) pages (approximately 250 words per double - spaced typed page), including abstract, text, tables, figures, and references (corresponding to 4 printed pages). Papers exceeding four printed pages will be subject to excess page charges. All manuscripts should be divided into the following sections:

(a) First page including the title of the presented work [not exceeding fifteen (15) words], full names and full postal addresses of all Authors, name of the Author to whom proofs are to be sent, key words, an abbreviated running title, an indication "review", "clinical", "epidemiological", or "experimental" study, and the date of submission. (Note: The order of the Authors is not necessarily indicative of their contribution to the work. Authors may note their individual contribution(s) in the appropriate section(s) of the presented work); (b) Abstract not exceeding 150 words, organized according to the following headings: Background/Aim - Materials and Methods/Patients and Methods - Results - Conclusion; (c) Introduction; (d) Materials and Methods/Patients and Methods; (e) Results; (f) Discussion; (g) Acknowledgements; (h) References. All pages must be numbered consecutively. Footnotes should be avoided. Review articles may follow a different style according to the subject matter and the Author's opinion. Review articles should not exceed 35 pages (approximately 250 words per double-spaced typed page) including all tables, figures, and references.

Figures. All figures (whether photographs or graphs) should be clear, high contrast, at the size they are to appear in the journal: 8.00 cm (3.15 in.) wide for a single column; 17.00 cm (6.70 in.) for a double column; maximum height: 20.00 cm (7.87 in.). Graphs must be submitted as photographs made from drawings and must not require any artwork, typesetting, or size modifications. Symbols, numbering and lettering should be clearly legible. The number and top of each figure must be indicated. Colour plates are charged.

Tables. Tables should be typed double-spaced on a separate page, numbered with Roman numerals and should include a short title.

References. Authors must assume responsibility for the accuracy of the references used. Citations for the reference sections of submitted works should follow the standard form of "Index Medicus" and must be numbered consecutively. In the text, references should be cited by number. Examples: 1 Sumner AT: The nature of chromosome bands and their significance for cancer research. Anticancer Res 1: 205-216, 1981. 2 McGuire WL and Chamnes GC: Studies on the oestrogen receptor in breast cancer. In: Receptors for Reproductive Hormones (O' Malley BW, Chamnes GC (eds.). New York, Plenum Publ Corp., pp 113-136, 1973.

Nomenclature and Abbreviations. Nomenclature should follow that given in "Chemical Abstracts", "Index Medicus", "Merck Index", "IUPAC –IUB", "Bergey's Manual of Determinative Bacteriology", The CBE Manual for Authors, Editors and Publishers (6th edition, 1994), and MIAME Standard for Microarray Data. Human gene symbols may be obtained from the HUGO Gene Nomenclature Committee (HGNC) (http://www.gene.ucl.ac.uk/). Approved mouse nomenclature may be obtained from http://www.informatics.jax.org/. Standard abbreviations are preferable. If a new abbreviation is used, it must be defined on first usage.

Clinical Trials. Authors of manuscripts describing clinical trials should provide the appropriate clinical trial number in the correct format in the text.

For International Standard Randomised Controlled Trials (ISRCTN) Registry (a not-for-profit organization whose registry is administered by Current Controlled Trials Ltd.) the unique number must be provided in this format: ISRCTNXXXXXXXX (where XXXXXXXX represents the unique number, always prefixed by "ISRCTN"). Please note that there is no space between the prefix "ISRCTN" and the number. Example: ISRCTN47956475.

For Clinicaltrials.gov registered trials, the unique number must be provided in this format: NCTXXXXXXXX (where XXXXXXXX represents the unique number, always prefixed by 'NCT'). Please note that there is no space between the prefix 'NCT' and the number. Example: NCT00001789.

Ethical Policies and Standards. ANTICANCER RESEARCH agrees with and follows the "Uniform Requirements for Manuscripts Submitted to Biomedical Journals" established by the International Committee of Medical Journal Editors in 1978 and updated in October 2001 (www.icmje.org). Microarray data analysis should comply with the "Minimum Information About Microarray Experiments (MIAME) standard". Specific guidelines are provided at the "Microarray Gene Expression Data Society" (MGED) website. Presentation of genome sequences should follow the guidelines of the NHGRI Policy on Release of Human Genomic Sequence Data. Research involving human beings must adhere to the principles of the Declaration of Helsinki and Title 45, U.S. Code of Federal Regulations, Part 46, Protection of Human Subjects, effective December 13, 2001. Research involving animals must adhere to the Guiding Principles in the Care and Use of Animals approved by the Council of the American Physiological Society. The use of animals in biomedical research should be under the careful supervision of a person adequately trained in this field and the animals must be treated humanely at all times. Research involving the use of human foetuses, foetal tissue, embryos and embryonic cells should adhere to the U.S. Public Law 103-41, effective December 13, 2001.

Submission of Manuscripts. Please follow the Instructions to Authors regarding the format of your manuscript and references. There are 3 ways to submit your article (NOTE: Please use only one of the 3 options. Do not send your article twice.):

- 1. To submit your article online please visit: IIAR-Submissions (http://www.iiar-anticancer.org/submissions/login.php)
- 2. You can send your article via e-mail to journals@iiar-anticancer.org. Please remember to always indicate the name of the journal you wish to submit your paper. The text should be sent as a Word document (*doc) attachment. Tables, figures and cover letter can also be sent as e-mail attachments.
- 3. You can send the manuscript of your article via regular mail in a USB stick, DVD, CD or floppy disk (including text, tables and figures) together with three hard copies to the following address:

John G. Delinasios

International Institute of Anticancer Research (IIAR)

Editorial Office of ANTICANCER RESEARCH,

IN VIVO, CANCER GENOMICS and PROTEOMICS.

1st km Kapandritiou-Kalamou Road

P.O. Box 22, GR-19014 Kapandriti, Attiki

GREECE

Submitted articles will not be returned to Authors upon rejection.

Galley Proofs. Unless otherwise indicated, galley proofs will be sent to the first-named Author of the submission. Corrections of galley proofs should be limited to typographical errors. Reprints, PDF files, and/or Open Access may be ordered after the acceptance of the paper. Requests should be addressed to the Editorial Office.

Copyright© 2014 - International Institute of Anticancer Research (J.G. Delinasios). All rights reserved (including those of translation into other languages). No part of this journal may be reproduced, stored in a retrieval system, or transmitted in any form or by any means, electronic, mechanical, photocopying, microfilming, recording or otherwise, without written permission from the Publisher.